

## Wound moulage venous leg ulcer, small, exudation phase

**Price inquiry:** +48 605999769, [kontakt@openmedis.pl](mailto:kontakt@openmedis.pl)

Product code: SM02005



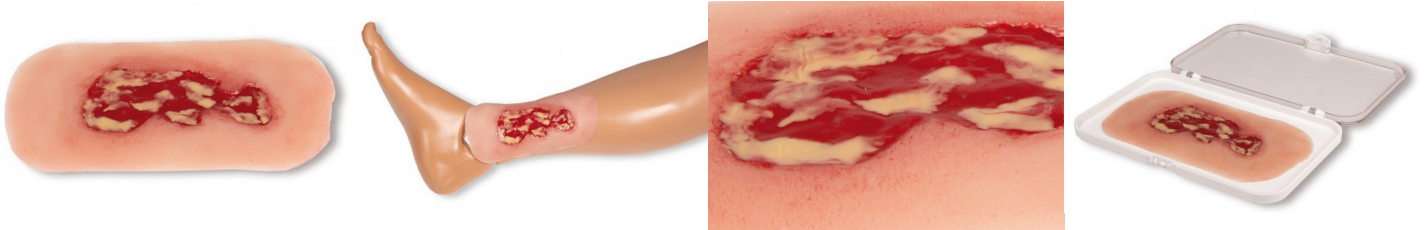

This self-adhesive wound represents a venous leg ulcer, a substance defect in the tissue of the lower leg as a result of a chronic venous insufficiency. The shown exudation phase represents the most common ulcer disease (60% to 80% of all ulcer diseases) in its untreated condition. Fibrin and excessive wound exsudate have to be removed during the wound cleaning. This small wound is perfect for adhering at the ankle or lower leg and adheres by itself. For longer use, it can be fixed with a special skin glue. All materials used in this product are dermatologically harmless.

Supplied with storage box.